

International Journal of Medical Science and Advanced Clinical Research (IJMACR)

Available Online at:www.ijmacr.com

Volume -7, Issue -6, December -2024, Page No. : 40-42

Pictorial Spectrum of Glenoid Labrum and Its Tears Presenting To Our Department

¹Dr David Mathews, Post Graduate, Department of Radiodiagnosis, A J Institute of Medical Sciences and Research Centre, Nh66, Kuntikan, Mangaluru, Karnataka

²Dr Fida Ramesh, Post Graduate , Department of Radiodiagnosis, A J Institute of Medical Sciences and Research Centre, Nh66, Kuntikan, Mangaluru, Karnataka

³Dr Sahana S, Intern, Department of Radiodiagnosis, A J Institute of Medical Sciences And Research Centre, Nh66, Kuntikan, Mangaluru, Karnataka

Corresponding Author: Dr Sahana S, Intern, Department of Radiodiagnosis, A J Institute of Medical Sciences and Research Centre, Nh66, Kuntikan, Mangaluru, Karnataka

How to citation this article: Dr David Mathews, Dr Fida Ramesh, Dr Sahana S, "Pictorial Spectrum of Glenoid Labrum and Its Tears Presenting To Our Department", IJMACR- December - 2024, Volume – 7, Issue - 6, P. No. 40 – 42.

Open Access Article: © 2024 Dr Sahana S, et al. This is an open access journal and article distributed under the terms of the creative common's attribution license (http://creativecommons.org/licenses/by/4.0). Which allows others to remix, tweak, and build upon the work non-commercially, as long as appropriate credit is given and the new creations are licensed under the identical terms.

Type of Publication: Original Research Article

Conflicts of Interest: Nil

Abstract

Introduction

The glenoid labrum is an oval fibrocartilagenous structure that follows the outline of the glenoid rim, deepening the glenoid fossa by 1/3rd, providing increased stability and enhancing rage of movements.

It is also a site of attachments of various ligaments, it lubricates and nourishes. The joint, also contributes to proprioception and pain sensations.

Labral pathologies, stemming from trauma (such as dislocations or direct blows), repetitive overuse, or shoulder instability, can lead to recurrent dislocations, bony injury, and arthritis.

Imaging plays a very important role in objective confirmation, classifying tears, preoperative planning and postoperative monitoring.

The antero and posterior tears are associated with clinical instability while superior lesions are clinically missed hence imaging is vital to diagnose it.

Aims and Objectives of the Study: -To accurately identify glenoid labrum tears and detect any anatomical variations, if present.

Materials and Methodology

Study Location: Department of Radiodiagnosis, AJ Institute of Medical Sciences, Mangalore. Study Duration: July1, 2023, to June 31, 2024

Sample Size: 40 patients.

Inclusion Criteria: Patients with a history of trauma or chronic shoulder pain accompanied by joint instability.

Exclusion Criteria: Patients with acute infections, a history of prior surgeries, pacemakers, metallic implants, claustrophobia, or other contraindications to MRI.

Imaging Protocols: The patient Will be subjected to MRI with multitude of sequences of T1 and T2 weighted, PD, PD-FS, FFE in axial, sagital and coronal planes in SIEMENS MAGNETOM 1.5 T Machine.

Report and analysis:

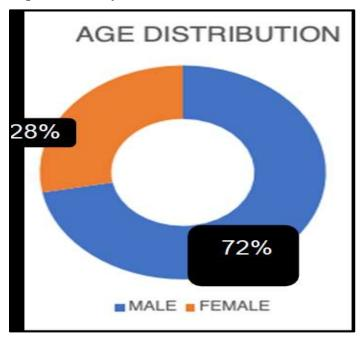

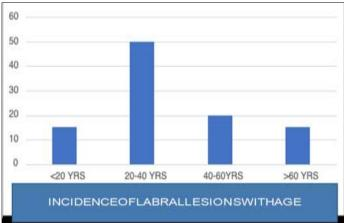

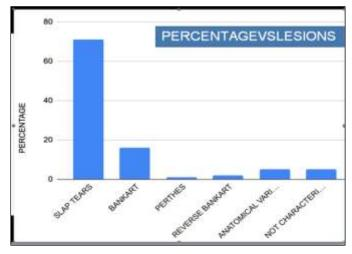

Discussion

- Among the 40 patients examined, the majority were males with a history of prior trauma.
- SLAP tears emerged as the most common lesion in the study population, predominantly involving anterosuperior regions.
- Anteroinferior tears were most frequently represented by Bankart lesions.
- Additionally, a few normal anatomical variations were identified in patients with chronic shoulder pain.
- Glenoid lesions were classified into three categories:
 - 1. SLAP Tears: Types range from 1 to 10.
 - Anteroinferior Lesions: Includes Bankart lesions, Perthes lesions, ALPSA, and GLAD lesions.
 - Posteroinferior Lesions: Includes reverse Bankart, reverse Perthes, POLPSA, and posterior GLAD lesions.

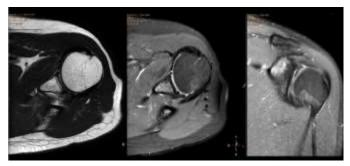

The given images describe a Anterosuperior labral lesion from 1-3° oclock position

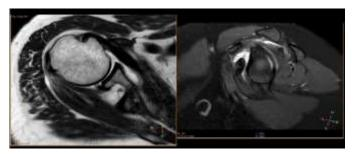

The images reveals A Postero- Superior Quadrant (9-12' O Clock) Position Labral Lesion

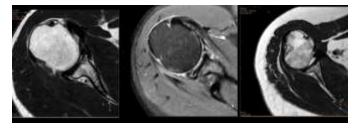

Osseous Bankart Lesion and Hillsacks Lesion

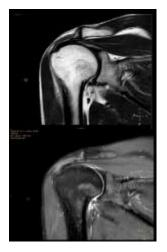

Hagl Lesion

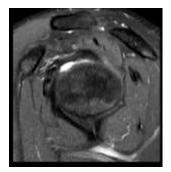

Sublaberal Foram

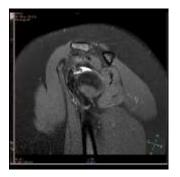

Buford Complex

Conclusion

The labrum is a complex structure with diverse anatomical variations and associated lesions, making the role of radiologists essential in preoperative diagnosis. Radiologists must identify and classify the three main types of labral injuries and provide precise imaging interpretations to prevent unnecessary surgical interventions.

References

- Zhang AL, Kreulen C, Ngo SS, Hame SL, Wang JC, Gamradt SC. Demographic trends in arthroscopic SLA Prepair in the United States. Am J Sports Med 2012;40(5):1144–1147.
- Chung C, Steinbach L . MRI of gleno humeral instability . In: Chung C, Steinbach L, eds. MRI of the upper extremity: shoulder, elbow, wrist and hand. Philadelphia, Pa: Wolters Kluwer Health/Lippincott Williams & Wilkins, 2010; 277–319.
- Knesek M, Skendzel JG, Dines JS, Altchek DW, Allen AA, Bedi A. Diagnosis and management of superior labral anterior posterior tears in throwing athletes. Am J Sports Med 2013;41(2):444–460.
- 4. BerginD, Schweitzer ME. Indirect magnetic resonance arthrography. Skeletal Radiol 2003;32(10): 551–558.