

# International Journal of Medical Science and Advanced Clinical Research (IJMACR)

Available Online at:www.ijmacr.com

Volume - 7, Issue - 6, November - 2024, Page No.: 101 - 107

# A Comparitive Study of High Frequency Ultrasonography and Magnetic Resonance Imaging in Shoulder Pathologies

<sup>1</sup>Dr Swathi V Kanakeri, Post Graduate Resident, Department of Radio-Diagnosis, MRMC, Kalaburagi

<sup>2</sup>Dr Sujay Jajee, Post Graduate Resident, Department of Radio-Diagnosis, MRMC, Kalaburagi

<sup>3</sup>Dr Shrishail S Patil, Professor, Department of Radio-Diagnosis, MRMC, Kalaburagi

**Corresponding Author:** Dr Swathi V Kanakeri, Post Graduate Resident, Department of Radio-Diagnosis, MRMC, Kalaburagi

**How to citation this article** Dr Swathi V Kanakeri, Dr Sujay Jajee, Dr Shrishail S Patil, "A Comparitive Study of High Frequency Ultrasonography and Magnetic Resonance Imaging in Shoulder Pathologies", IJMACR- November - 2024, Volume – 7, Issue - 6, P. No. 101 – 107.

**Open Access Article:** © 2024, Dr Swathi V Kanakeri, et al. This is an open access journal and article distributed under the terms of the creative common's attribution license (http://creativecommons.org/licenses/by/4.0). Which allows others to remix, tweak, and build upon the work non-commercially, as long as appropriate credit is given and the new creations are licensed under the identical terms.

Type of Publication: Original Research Article

**Conflicts of Interest: Nil** 

#### **Abstract**

**Introduction:** Shoulder pathologies are a frequent cause of pain and disability in the shoulder area. The most common issues affecting the shoulder include impingement, rotator cuff injuries, and instability, with adhesive capsulitis and biceps tendinopathy also being relatively common.

Patients experiencing shoulder pain, with or without limited range of motion, are often referred to radiologists for evaluation. Clinical examinations and plain radiographs help in choosing the appropriate subsequent diagnostic modality. Early diagnosis facilitates effective surgical treatment planning, preventing functional impairment.

Sonographic evaluation of the rotator cuff began over two decades ago, though it was not initially popular among radiologists due to early reports showing unfavorable results. Traditionally, arthrography was widely used for shoulder joint assessment, but its invasive nature, associated discomfort, and risks have led to it being largely replaced by MRI, which provides the same diagnoses more easily.

#### **Aims and Objective**

- To study the accuracy and relative role of high frequency ultrasound and MRI in imaging of painful shoulder.
- 2. To study the tendinopathic changes, partial thickness and full thickness rotator cuff tears.

## **Materials and Methods**

A prospective study conducted in patients with clinically suspected pathologies of shoulder. A total of 50 individuals participated in the study. MR imaging was done with 1.5T MRI scanner (Philips Achieva) using

shoulder coil and the relevant sequences were selected. USG was done with GE LOGIQ P9.

#### Result

Partial articular surface supraspinatus tear was the most common diagnosis in this study seen in 10 (20 %) of this group, followed by full thickness supraspinatus tear (n = 9, 18 %) and degenerative tendinosis (n = 5, 10 %). Biceps tendinosis was seen in 3 patients (6 %). Infraspinatus involvement accounted only for 2 cases (4%).

### **Conclusion**

- MRI is a versatile investigation tool for studying all internal derangements of shoulder affording great soft tissue contrast and multi-planar imaging.
- With the benefit of being cost effective tool USG is comparable to MRI in detection of full thickness tears of rotator cuff tendons.
- 3. But MRI is better than USG for detection of partial thickness tears of rotator cuff tendons.
- MRI is an efficient tool in evaluation of shoulder instability with high sensitivity even without arthrography.
- 5. The clinical applications of High-Resolution Ultrasonography have been extended apart from rotator cuff evaluation to detection of Hill Sachs lesion, bony Bankart lesion, synovial thickening, effusions in joint and in subacromial bursa, biceps tendinosis, rotator cuff tendon calcifications, and guiding needle for MR arthrographic contrast injection & joint fluid aspiration. However, it suffers serious drawbacks in evaluation of labral and cartilaginous lesions.
- 6. Type III acromion morphology is a significant risk factor for the development of rotator cuff tears.

#### **Inclusion criteria**

The study includes patients with shoulder pain and shoulder instability

#### **Exclusion criteria**

- Known cases of rheumatoid arthritis and seronegative arthritis
- 2. Known cases of metabolic bone disorders
- 3. Patient having history of claustrophobia.

**Keywords:** Rotator Cuff Injuries, MRI, Radiologists, MR Imaging

### Introduction

The shoulder joint is often overlooked despite its pivotal role in human evolution. Its unique structure, extending horizontally from the neck like a coat hanger, allows for unparalleled freedom of arm movement, crucial for manipulation and the ability to throw with precision and force [1]. This mobility, however, comes at the cost of stability in the ball-and-socket joint configuration, making the shoulder susceptible to various pathologies from overuse, trauma, and other causes.

When it comes to diagnostic imaging, MRI (Magnetic Resonance Imaging) excels with its exceptional soft tissue resolution, making it the preferred non-invasive method for assessing shoulder morphology and pathology [1]. MRI's capability to visualize cross-sectional slices from various angles enhances the detailed examination of both normal and abnormal shoulder structures. Techniques like arthrography further enhance its diagnostic utility by highlighting intra-articular abnormalities withcontrast injection.

In contrast, high-resolution ultrasound provides a costeffective and efficient means to evaluate the shoulder, focusing primarily on rotator cuff and bicipital tendon issues while expanding to diagnose other pathologies. [2] Its non-invasive nature and real- time imaging capabilities are particularly advantageous for dynamic assessments, crucial for detecting subtle tendon abnormalities and monitoring post-surgical repairs effectively.<sup>[3]</sup>

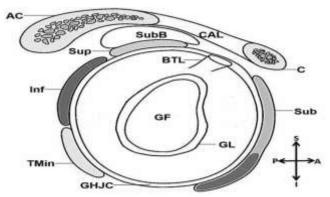

Figure 1: Axial view of tendons of rotator cuff

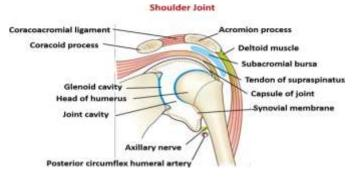

Figure 2: Ligaments of shoulder joint.

## Result

- Sensitivity of MRI is higher compared to USG for any kind of rotator cuff tears with statistical significance.
- There is high value for a negative report of a rotator cuff tear in predicting the diagnostic outcome using MRI as compared to USG, there is significant difference.
- 3. Good agreement between USG and MRI (kappa value of 0.67).

Partial articular surface supraspinatus tear was the most common diagnosis in this study seen in 10 (20 %) of this group, followed by full thickness supraspinatus tear (n = 9, 18 %) and degenerative tendinosis (n = 5, 10 %).

Biceps tendinosis was seen in 3 patients (6 %). Infraspinatus involvement accounted only for 2 cases (4%). The results of present study correlate well with the literature especially with studies done by Burl DL et al<sup>6</sup> in 1986 and Magee et al<sup>7</sup> in 2009. Not much of specificity studies are available but whoever have reported have stated specificity of 100% reconfirming the value of positive report of full thickness tear to be absolute.

The study group comprised of fifty patients with symptoms and signs related to the shoulder joint.

#### **Sex Distribution**

Table 1:

Sex	Frequency	Percentage
male	38	76
female	12	24

Graph 1:

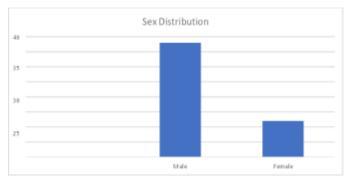

Comment Involvement of males was more as compared to females.

#### **Age Distribution**

Table 2:

Age Group	Frequency
21-30	6
31 – 40	1
41 - 50	8
51 – 60	3
61 - 70	7
71 - 80	5

## Graph 2:

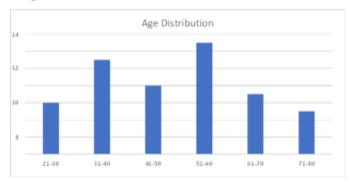

Table 3: Rotator cuff pathologies and their detection:

Diagnosis in 36 cases	Frequency	USG	MRI
Supraspinatus Tendinosis	5	5	5
Full thickness supraspinatus	9	7	9
tear			
Partial Intrasubstance	7	2	5
supraspinatus tear			
Partial bursal surface	5	4	5
supraspinatus tear			
Partial articular surface	10	7	10
supraspinatus tear			
Full thickness Infraspinatus	1	0	1
tear			
Partial thickness infraspinatus	1	0	1
tear			
Biceps tendinosis	3	3	3

Graph 3: Frequency of rotator cuff pathologies and absolute detection rate

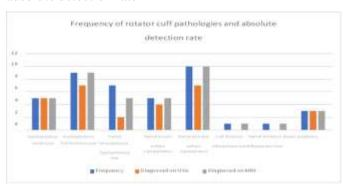

Frequency of rotator cuff pathologies and absolute detection rate

Table 4: Instability

Diagnosis in 22 cases	Frequency	USG	MRI
Hill Sachs lesion	11	9	11
Bony Bankart lesion	5	3	5
Labroperiosteal	4	0	4
Bankart lesion			
ALPSA	2	0	2
Perthes lesion	2	0	2
SLAP	6	0	6

Graph 4: Frequency of findings in instability and absolute detection rate

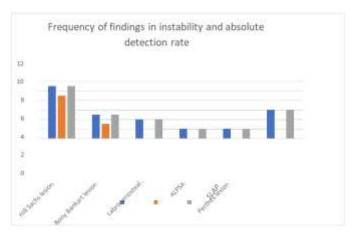

## **Discussion**

Initially, the use of ultrasound (USG) in the musculoskeletal system was limited to early identification of tumours and detecting effusions. Its use expanded significantly with the introduction of high-frequency linear array probes and the growing expertise and interest globally. Nowadays, USG is ideal for examining superficial joints and structures, offering the benefit of real-time dynamic imaging.

Conversely, MRI has long been used for musculoskeletal diagnosis and has advanced rapidly with the development of high-field superconducting magnets, specialized coils (such as shoulder and Flex M coils), and new sequences that effectively suppress fat uniformly.

Both USG and MRI are valuable tools for evaluating internal shoulder issues.

MRI excels in soft tissue resolution and multi-planar imaging, allowing for detailed views of various angled structures. USG is cost-effective, patient-friendly, allows dynamic assessment, and is especially useful for guiding arthrography. Neither technique involves radiation exposure, making them safe for repeated use and for use in pregnant patients without safety concerns.

In this study both USG and MRI have significantly contributed to diagnostic information in all categories of shoulder pathologies

Case 1: 66 year old patient presented with trauma to left shoulder

Full thickness tear of supra and infraspinatous tendons

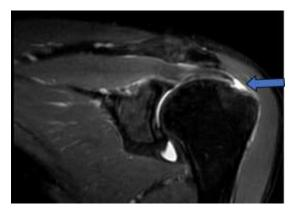

Full thickness tear of supra and infraspinatous tendons

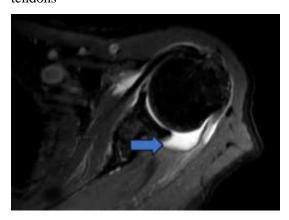

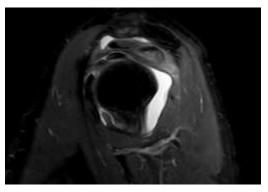

Corresponding USG image showing Supra spinatus tendon tear and joint effusion

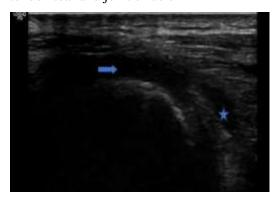

Case 2:

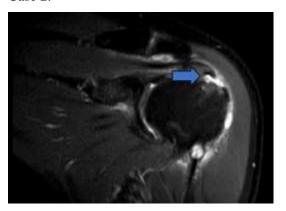

Full thickness tear at insertion of supraspinatus with marrow contusion

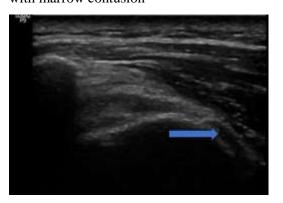

Corresponding ultrasound image shows fluid at its attachment

Case 3: 45 year old male patient with complaints of recurrent dislocation of shoulder since 4 months SLAP II lesion (Superior Labral anterior and posterior lesion)

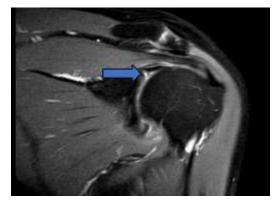

**Case 4:** 35 year old female with complaints of recurrent dislocation of right shoulder.

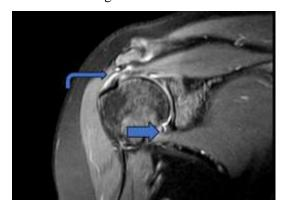

Bankarts lesion with partial thickness tear of the supraspinatus tendon.

AC joint arthrosis with minimal effusion is also noted.

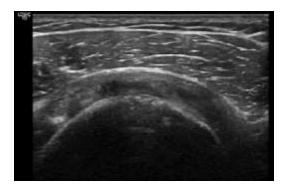

Corresponding USG image shows partial thickness tear of the supraspinatus tendon

Case 5: A 39 year old male patient presented with shoulder pain after RTA.

SLAP II tear. Intramuscular deltoid muscle edema is also noted.

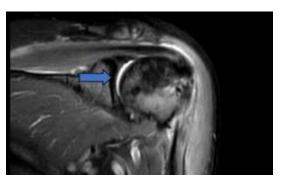

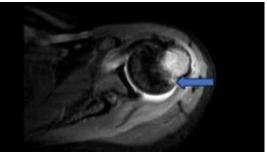

Hill sach's lesion with partial thickness tear of supraspinatus tendon

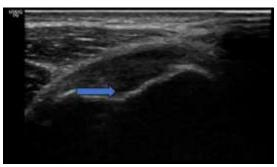

Hill Sachs lesion confirmed on USG

## References

- Horsley IG, Fowler EM, Rolf CG. Shoulder injuries in professional rugby: a retrospective analysis. J Orthop Surg Res. 2013;8(1):9.
- Papatheodorou A, Ellinas P, Takis F, Tsanis A, Maris I, Batakis N. US of the Shoulder: Rotator Cuff

- and Non–Rotator Cuff Disorders. RadioGraphics. 2006 Jan;26(1):e23–e23.
- 3. Neethling-du Toit M, De Villiers R. Anterior approach v. posterior approach ultrasound-guided shoulder arthrogram injection. S Afr j radiol. 2008 Mar 5;12(3):60.
- Cooper DE, Arnoczky SP, O'Brien SJ, Warren RF, DiCarlo E, Allen AA. Anatomy, histology, and vascularity of the glenoid labrum. An anatomical study. J Bone Joint Surg Am. 1992 Jan;74(1):46–52.
- Loredo R, Longo C, Salonen D, Yu J, Haghighi P, Trudell D, et al. Glenoid labrum: MR imaging with histologic correlation. Radiology. 1995 Jul;196(1):33–41.
- Moseley HF, Övergaard B. The anterior capsular mechanism in Recurrent anterior dislocation of the shoulder. The Journal of Bone and Joint Surgery British volume. 1962 Nov;44-B(4):913–27.
- Magee T. 3-T MRI of the Shoulder: Is MR Arthrography Necessary? American Journal of Roentgenology. 2009 Jan;192(1):86–92.
- 8. Rafii M, Firooznia H. Variations of normal glenoid labrum. American Journal of Roentgenology. 1989 Jan 1;152(1):201–2.
- Turkel SJ, Panio MW, Marshall JL, Girgis FG. Stabilizing mechanisms preventing anterior dislocation of the glenohumeral joint. J Bone Joint Surg Am. 1981 Oct;63(8):1208–17.
- Petersilge CA, Witte DH, Sewell BO, Bosch E, Resnick D. Normal regional anatomy of the shoulder. Magn Reson Imaging Clin N Am. 1997 Nov;5(4):667–81.